1. Ovary at low power.



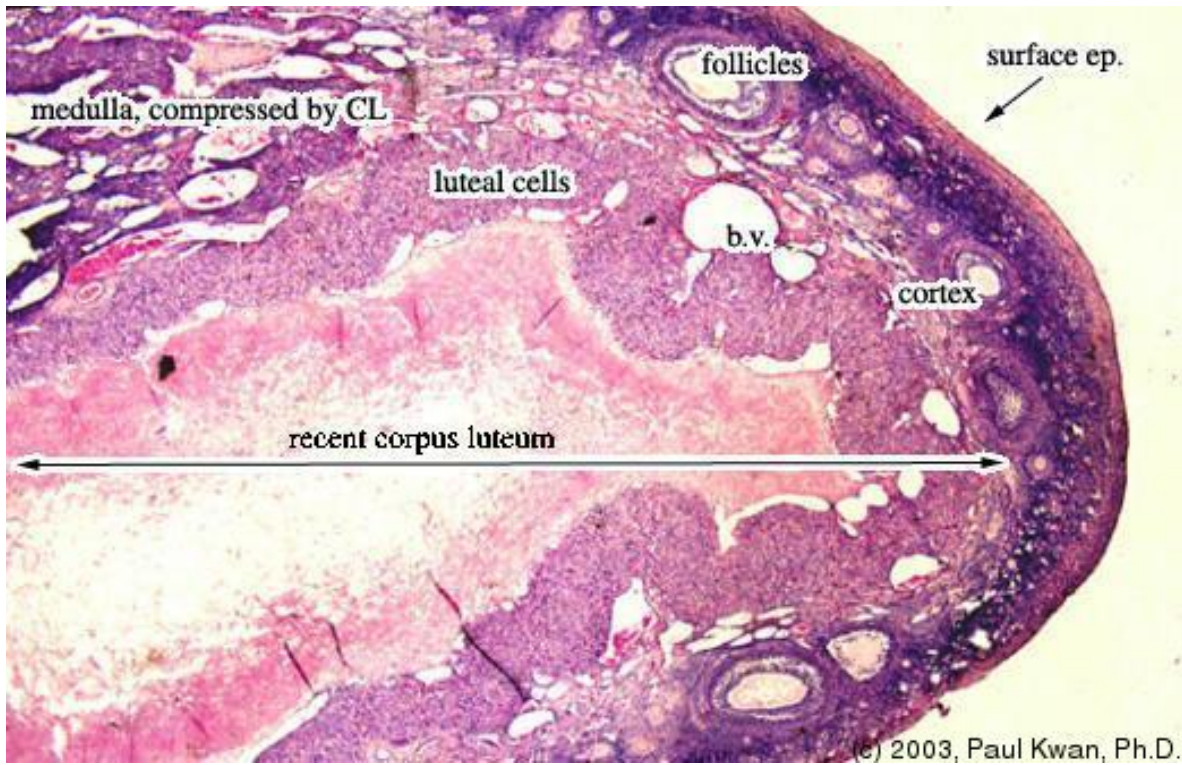

2. Primordial follicles in feline ovary.



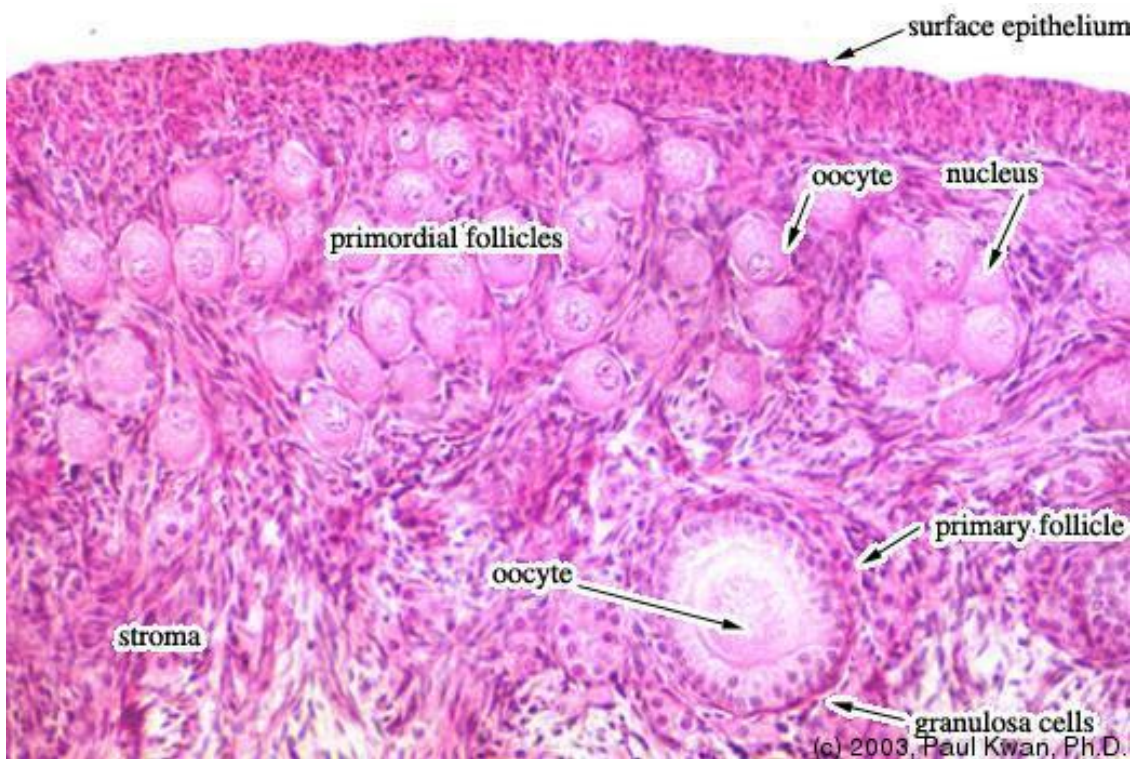

3. Primary follicle in feline ovary.



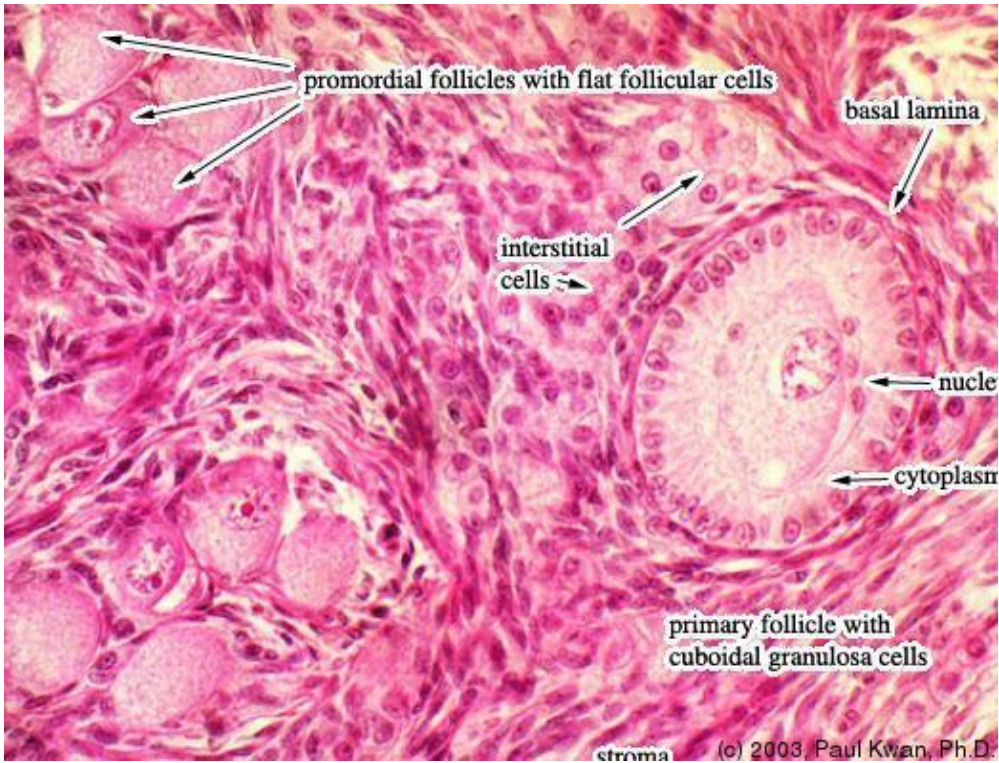

4. Secondary follicle in the ovary of a cat.



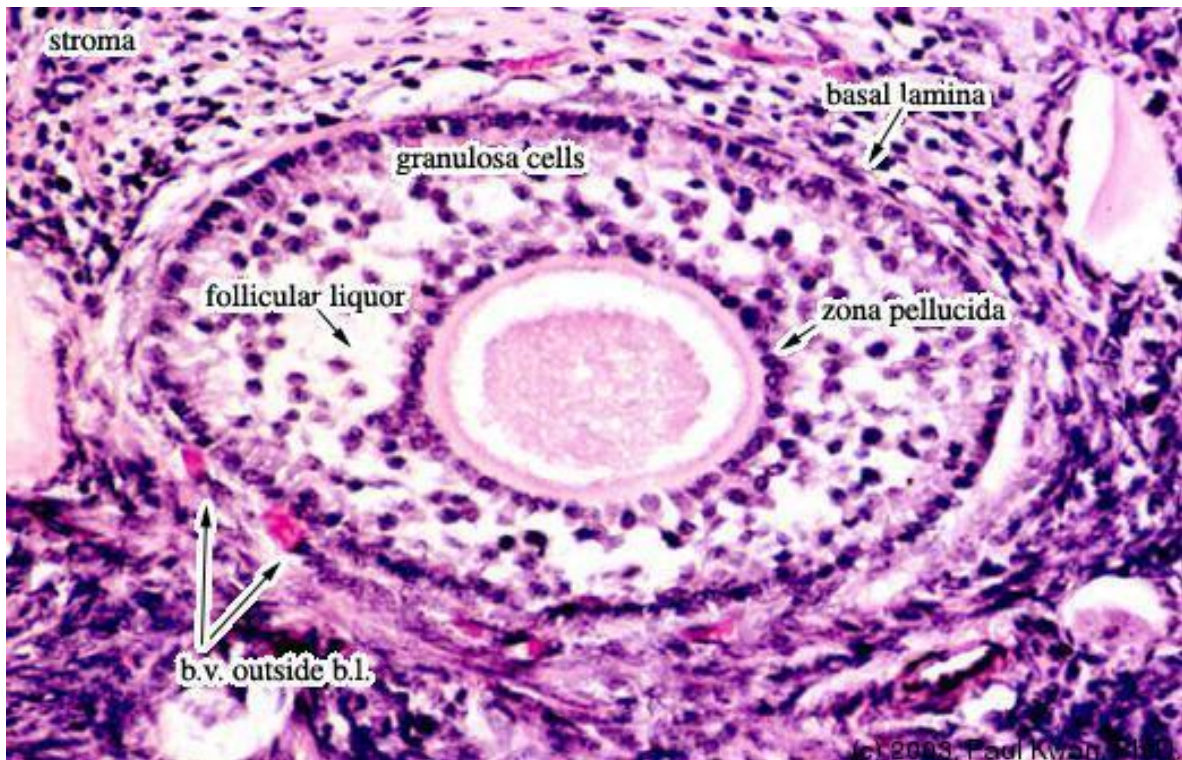

5. Secondary follicle with small antrum.



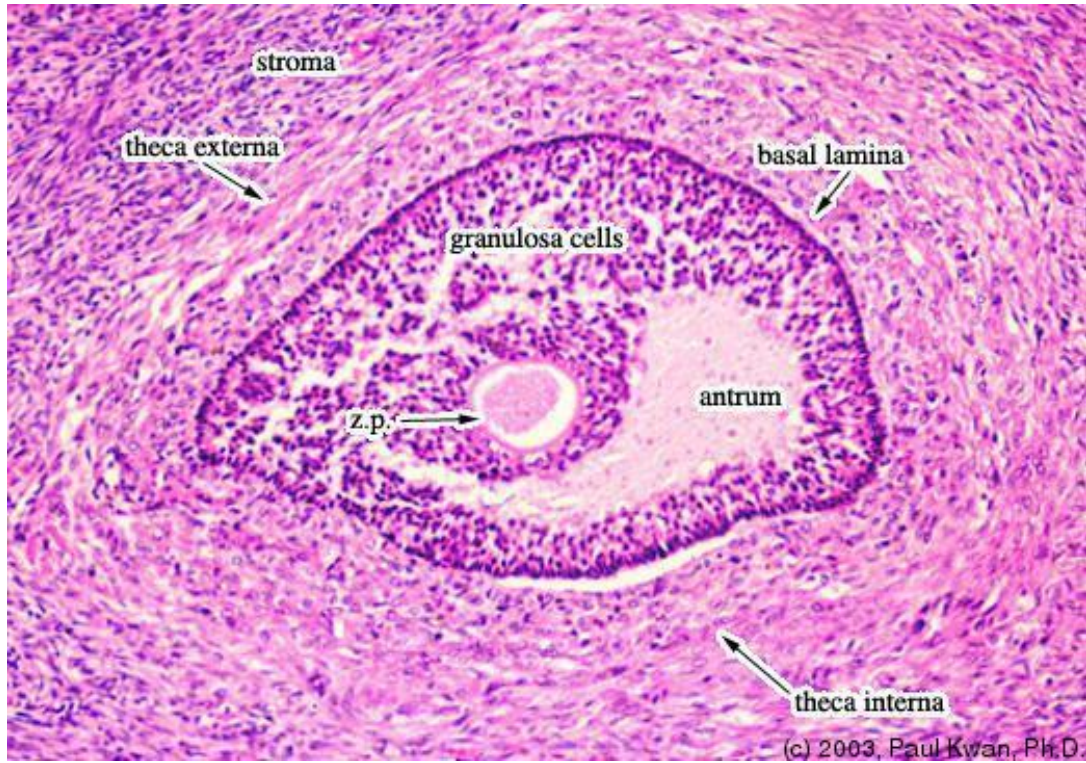

6. Secondary follicle with antrum.



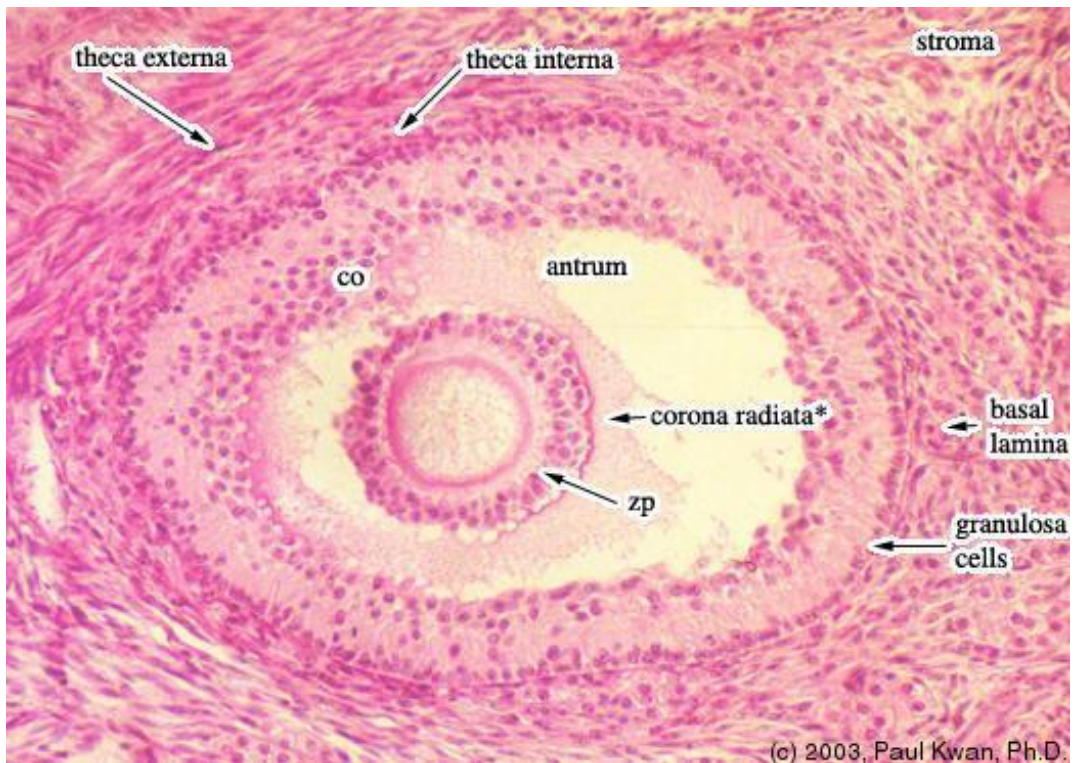

7. Secondary follicle with large antrum.



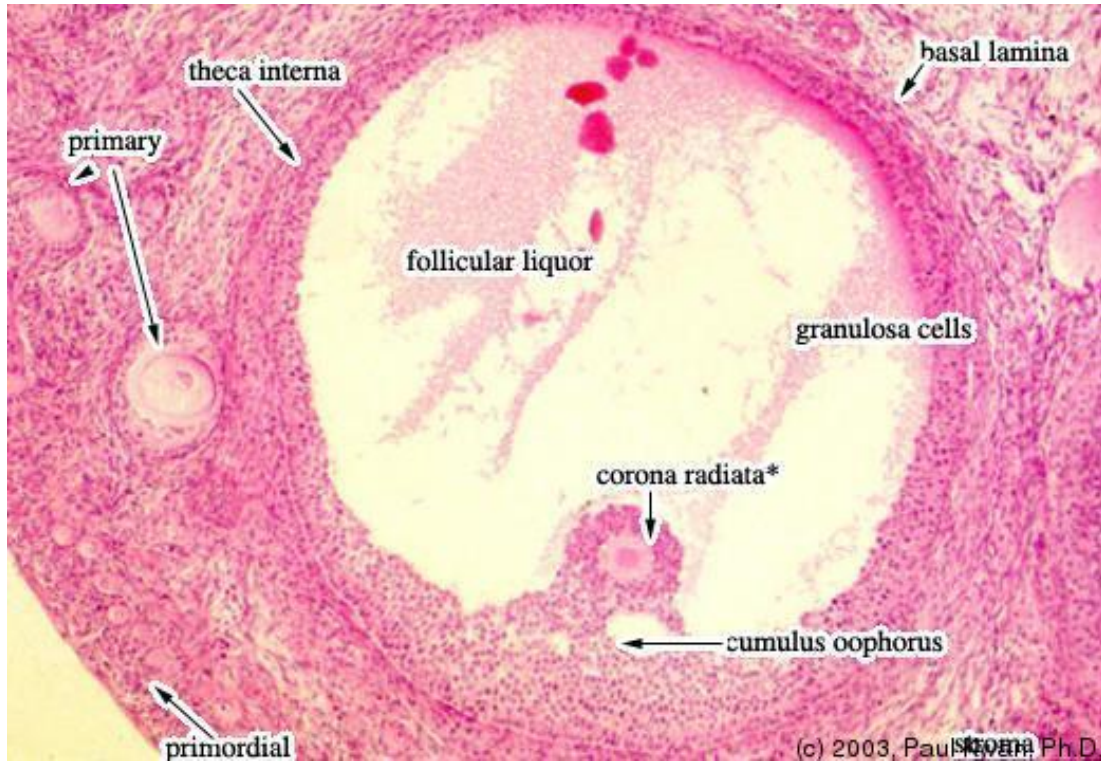

8. Cumulus oophorus in a secondary follicle.



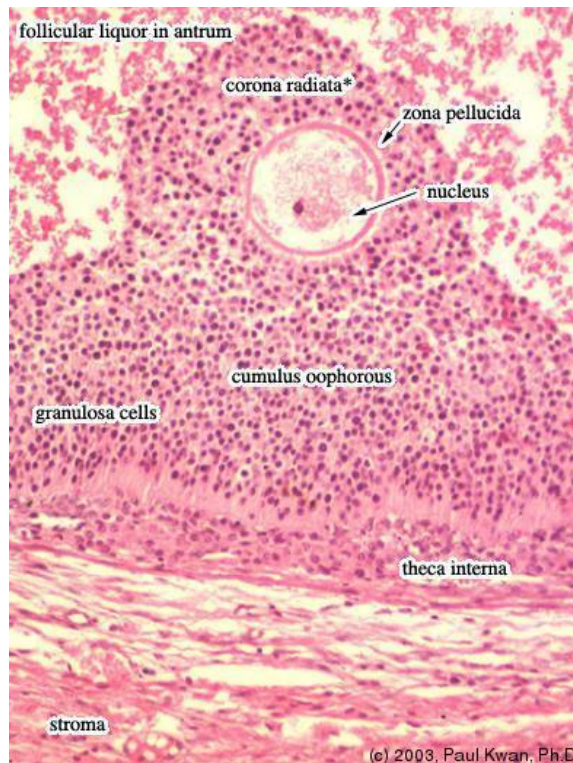

9. Mature and immature follicles. A size comparison.



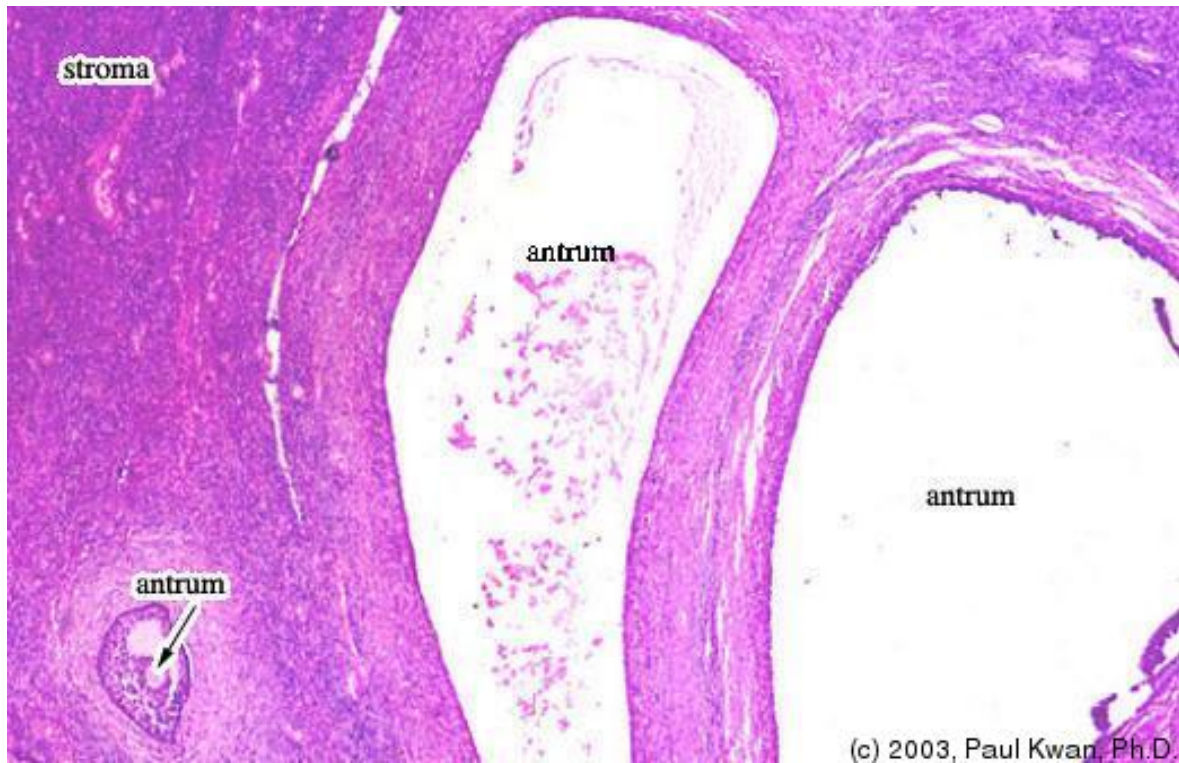

10. Corpus luteum, recent.



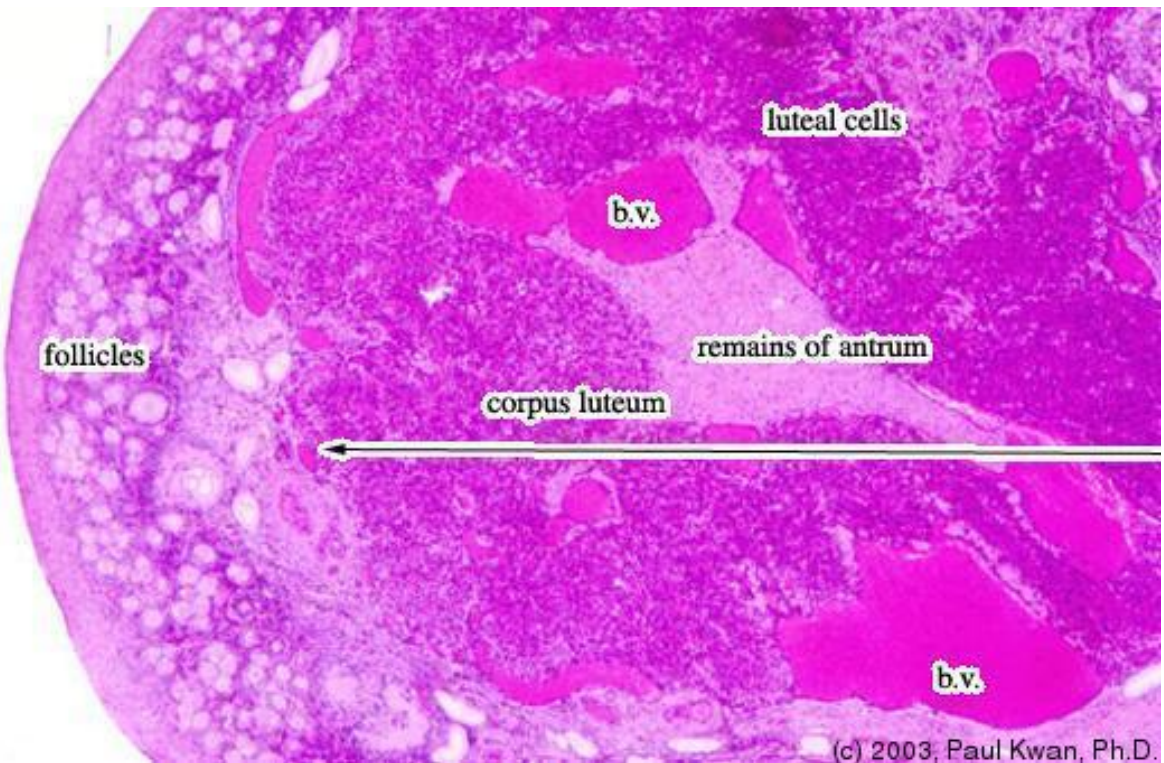

11. Corpus luteum, low power.



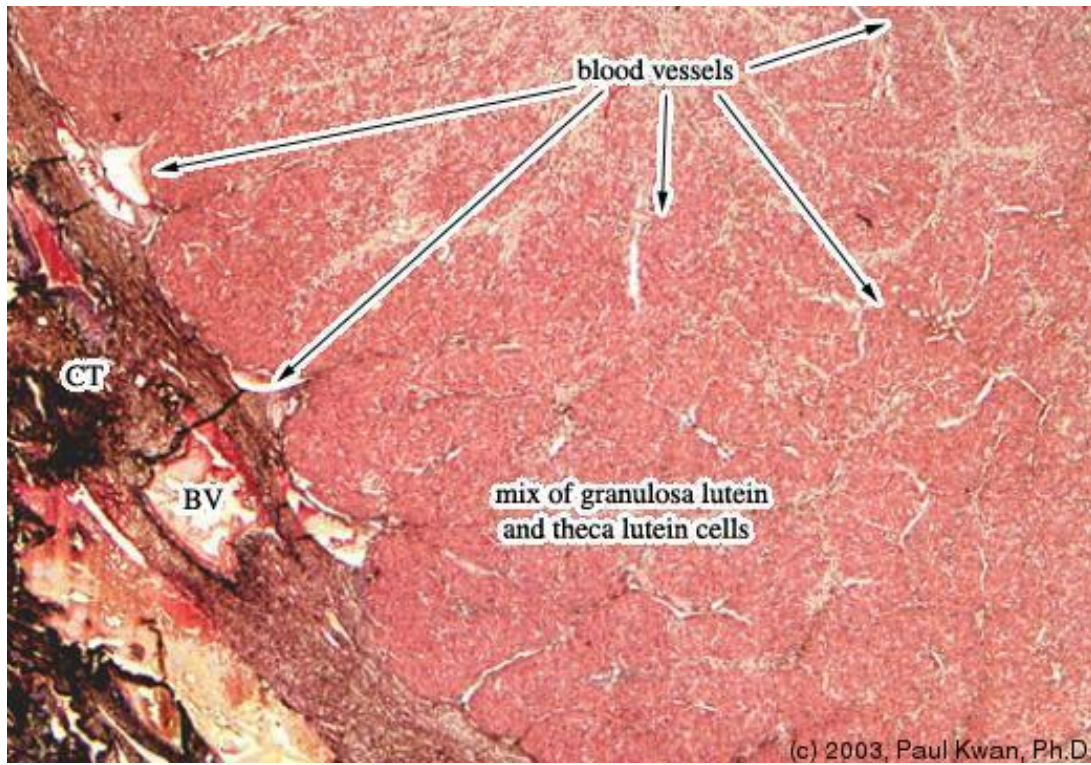

12. Corpus albicans at low power.



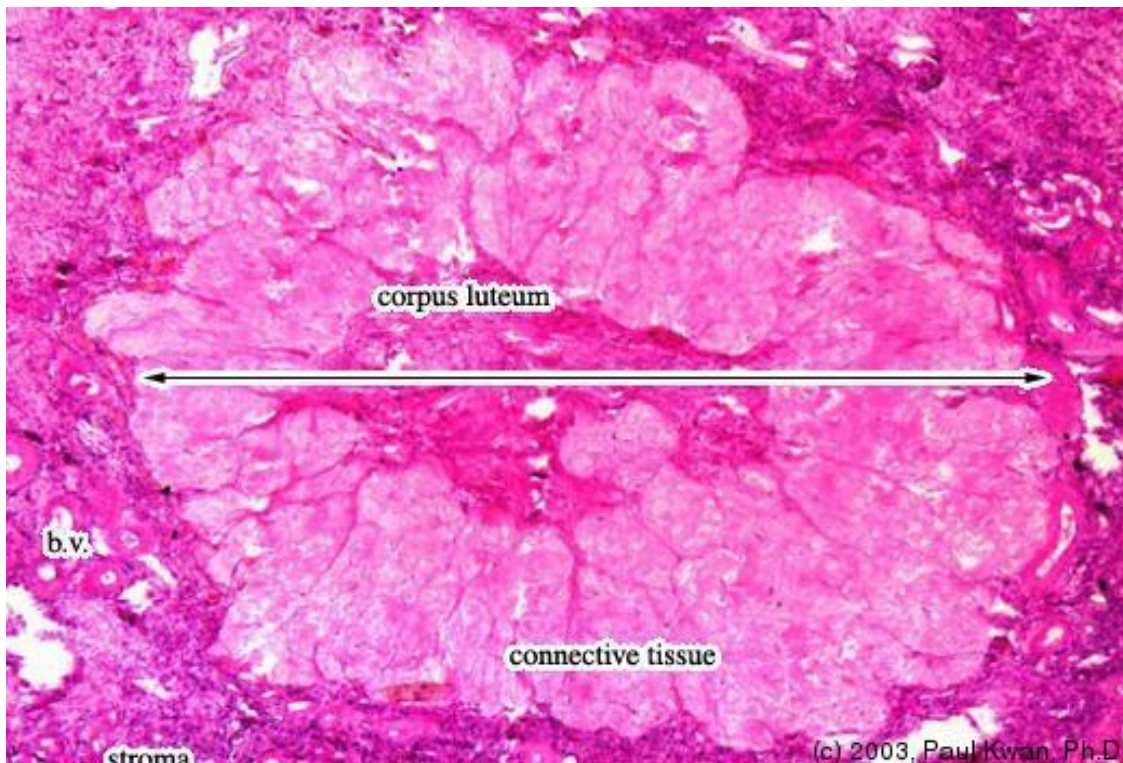

13. Higher magnification of a corpus albicans.



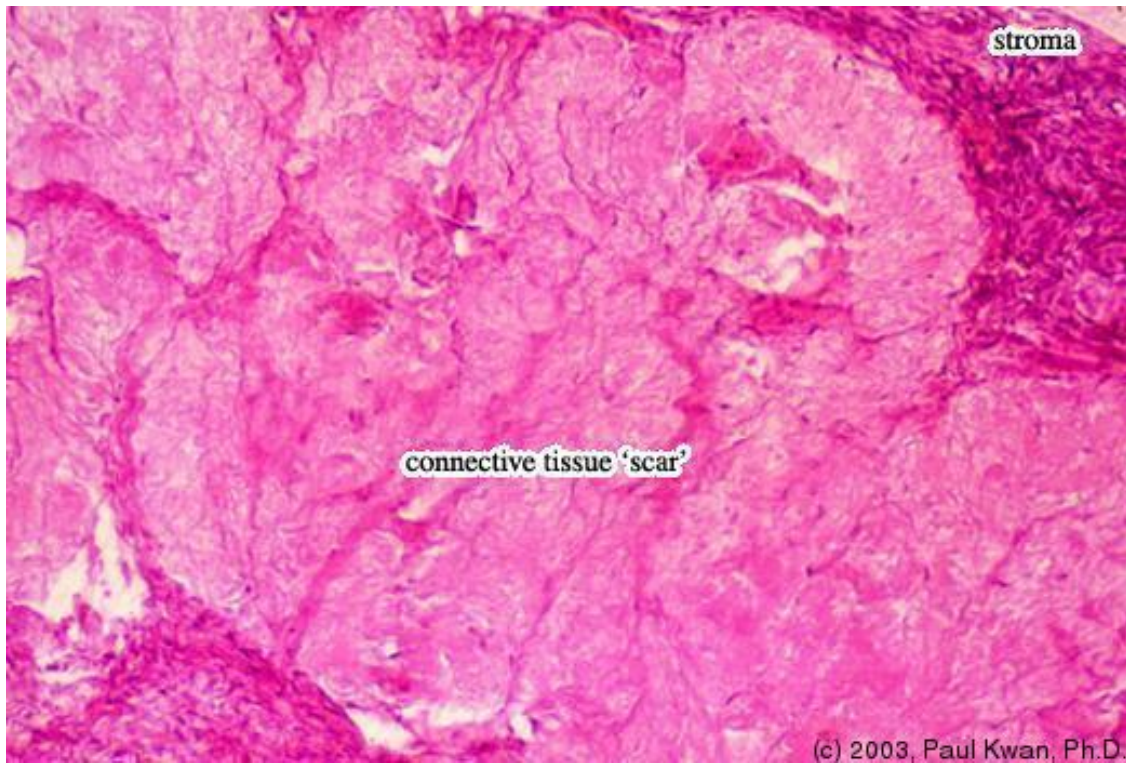

14. Oviduct at low power.



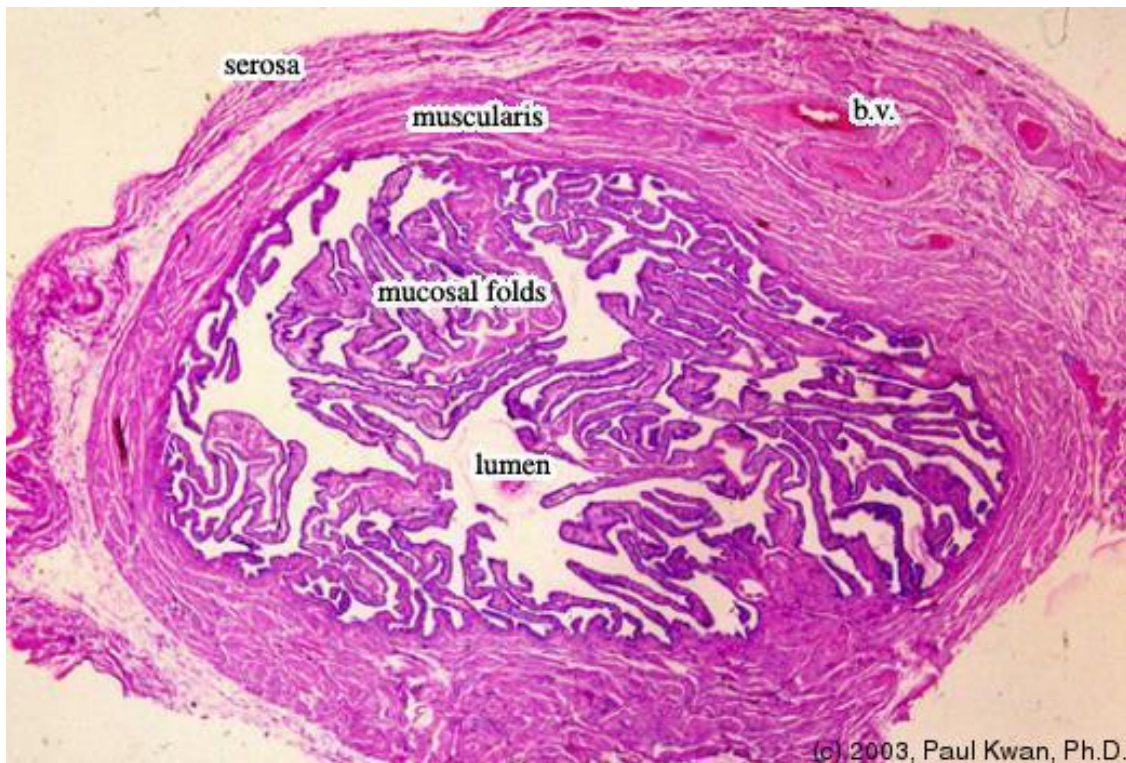

15. Epithelium of oviduct mucosa.



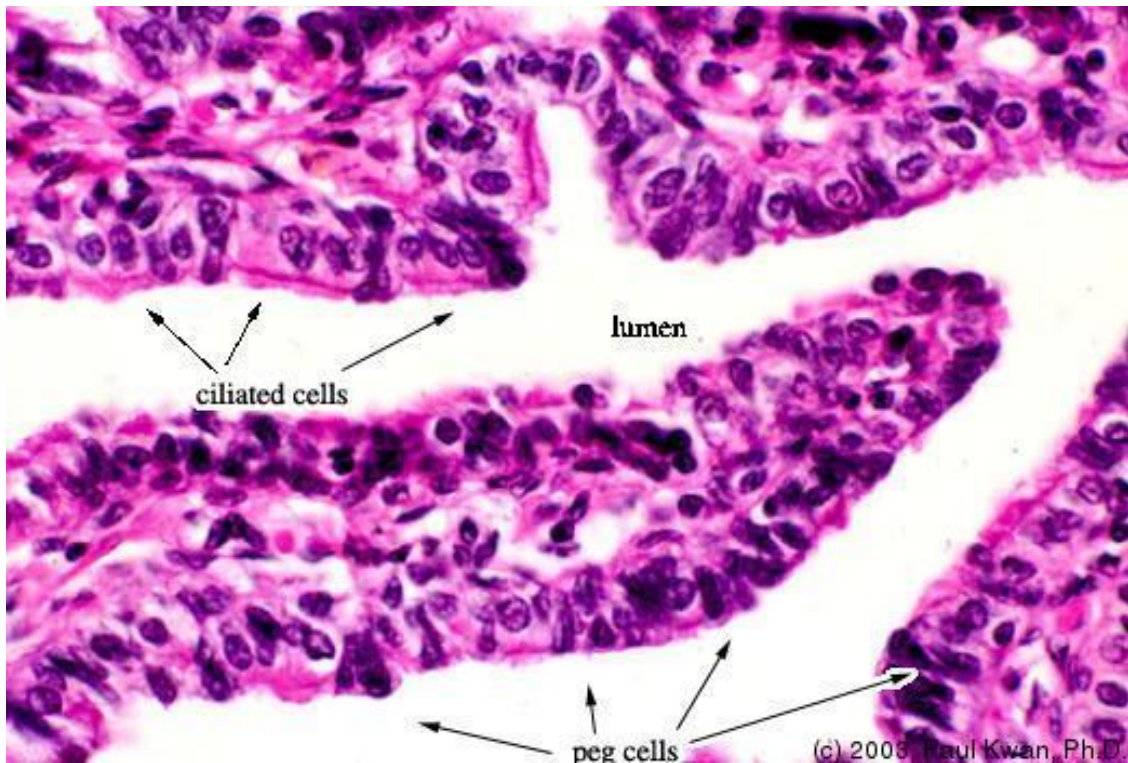

16. Uterine horn of sheep with caruncles.



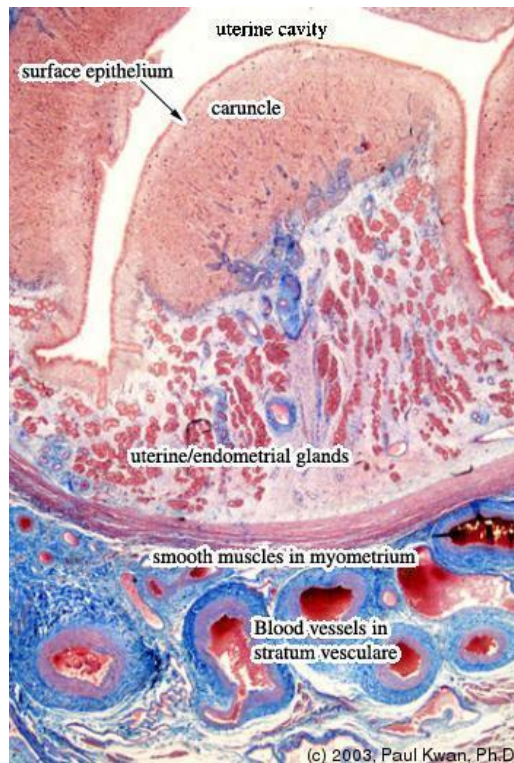

17. Glandular area of the endometrium.



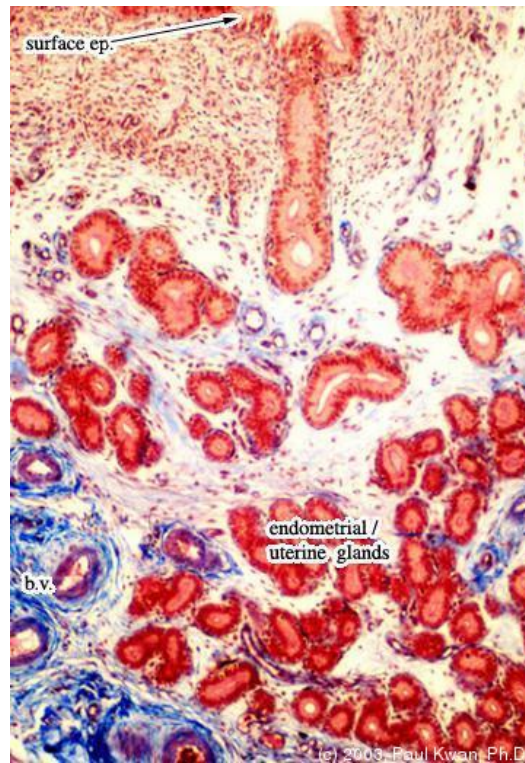

18. Lactating mammary gland from a cat.



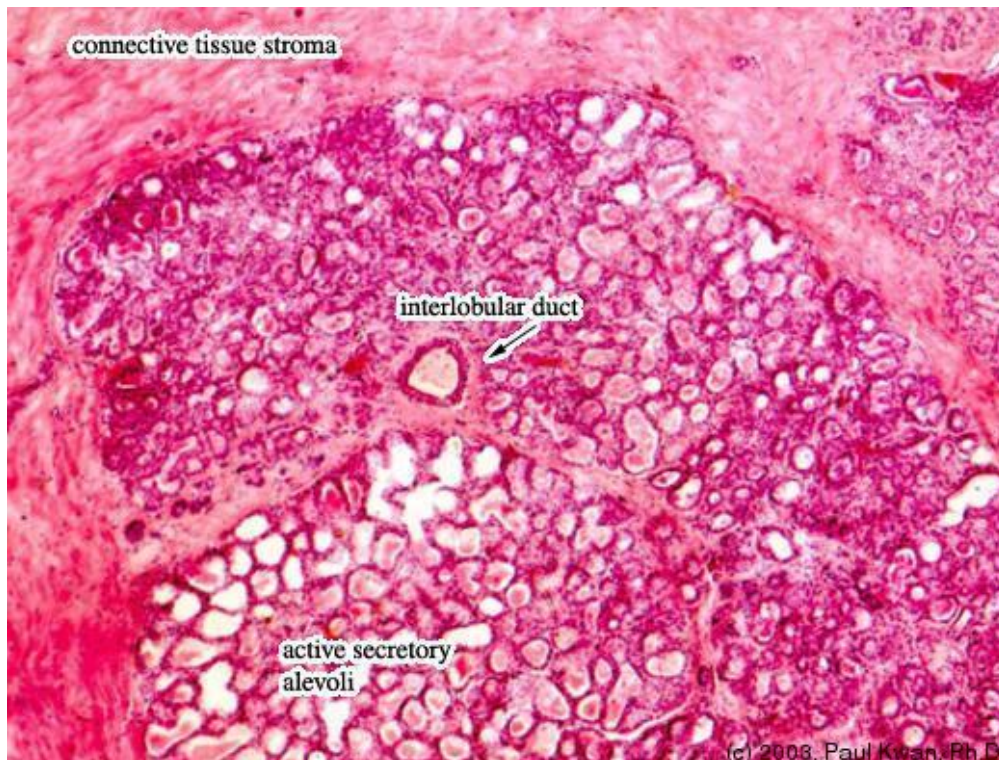

19. Mammary gland with interlobular duct, lactating.



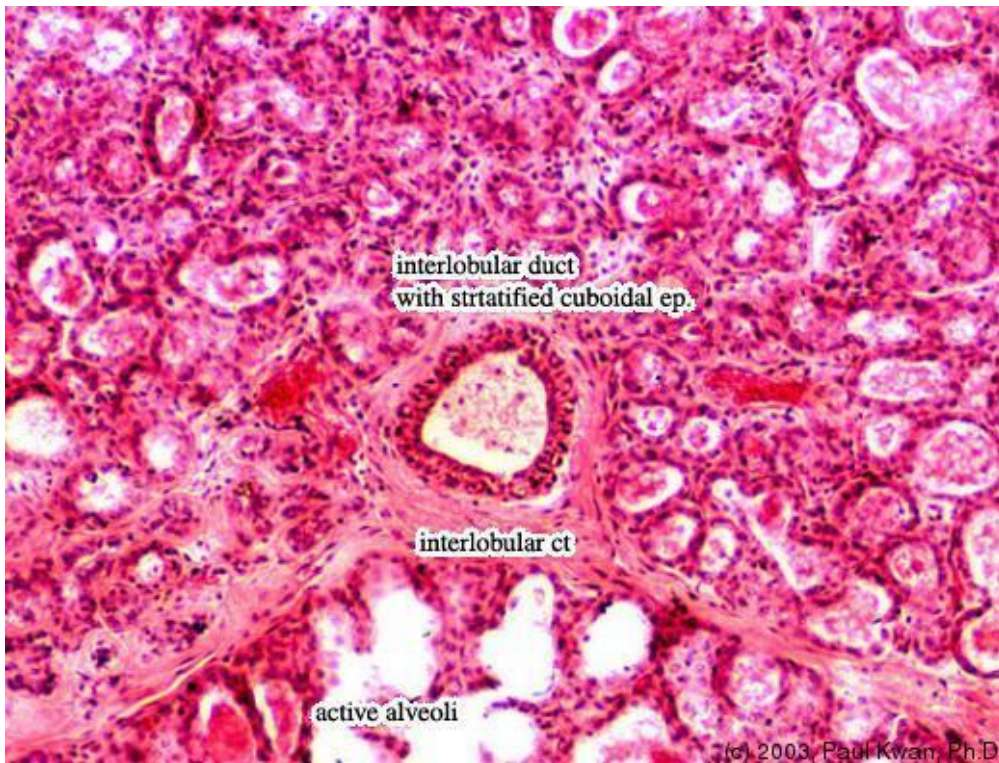

20. Higher magnification of secretory acini in lactating mammary...

